



# LUND UNIVERSITY

## Impact of ventilation/perfusion single-photon emission computed tomography on treatment duration of pulmonary embolism.

Begic, Amela; Opanković, Emina; Cukić, Vesna; Rustempašić, Medzida; Bašić, Amila; Miniati, Massimo; Jögi, Jonas; Bajc, Marika

*Published in:*  
Nuclear Medicine Communications

*DOI:*  
[10.1097/MNM.0000000000000224](https://doi.org/10.1097/MNM.0000000000000224)

2015

[Link to publication](#)

### *Citation for published version (APA):*

Begic, A., Opanković, E., Cukić, V., Rustempašić, M., Bašić, A., Miniati, M., Jögi, J., & Bajc, M. (2015). Impact of ventilation/perfusion single-photon emission computed tomography on treatment duration of pulmonary embolism. *Nuclear Medicine Communications*, 36(2), 162-167. <https://doi.org/10.1097/MNM.0000000000000224>

*Total number of authors:*  
8

### **General rights**

Unless other specific re-use rights are stated the following general rights apply:  
Copyright and moral rights for the publications made accessible in the public portal are retained by the authors and/or other copyright owners and it is a condition of accessing publications that users recognise and abide by the legal requirements associated with these rights.

- Users may download and print one copy of any publication from the public portal for the purpose of private study or research.
- You may not further distribute the material or use it for any profit-making activity or commercial gain
- You may freely distribute the URL identifying the publication in the public portal

Read more about Creative commons licenses: <https://creativecommons.org/licenses/>

### **Take down policy**

If you believe that this document breaches copyright please contact us providing details, and we will remove access to the work immediately and investigate your claim.

LUND UNIVERSITY

PO Box 117  
221 00 Lund  
+46 46-222 00 00

# Impact of ventilation/perfusion single-photon emission computed tomography on treatment duration of pulmonary embolism

Amela Begić<sup>a</sup>, Emina Opanković<sup>a</sup>, Vesna Čukić<sup>b</sup>, Medzida Rustempašić<sup>b</sup>, Amila Bašić<sup>a</sup>, Massimo Miniati<sup>d</sup>, Jonas Jögi<sup>c</sup> and Marika Bajc<sup>c</sup>

**Purpose** The aim of the study was to establish whether the duration of anticoagulant (AC) therapy can be tailored, on an objective basis, by using ventilation/perfusion single-photon emission computed tomography (V/P SPECT) and to assess the extent of residual perfusion defects over time. In particular, we addressed the following: (a) is the extent of perfusion recovery at 3 months of initial pulmonary embolism (PE) diagnosis a satisfactory criterion for deciding the duration of oral AC? (b) Is it safe to withdraw AC at 3 months if perfusion recovery is complete?

**Patients and methods** Of 269 consecutive patients with suspected PE, 100 patients were diagnosed with PE using V/P SPECT. Sixty-seven patients with acute PE were followed up clinically and with V/P SPECT at 3 months. Sixty-four patients were subject to review and examination using V/P SPECT for a period of 6 months and 33 were followed up only clinically. Therapy was terminated after 3 months if perfusion was normalized, and patients were free of symptoms and the risk of hypercoagulability. Initial extension of PE did not have an impact on decision making.

**Results** PE extension varied from 10 to 70% in the acute stage. After 3 months, complete resolution of PE was found in 48 patients. The treating pulmonologist decided to terminate therapy in 35 (73%) patients and to continue AC in 13 patients because of persistent risk factors. Six months later, at the second control stage, 53 patients had complete

recovery of pulmonary perfusion. Eleven patients still had perfusion defects at 6 months. No recurrence was identified at 6 months in the 35 patients whose therapy was terminated after 3 months. No bleeding effects were observed in any of the patients during the 6-month follow-up.

**Conclusion** This study shows that AC therapy can be tailored, on an objective basis, by using V/P SPECT. Normalization of perfusion at 3 months of initial PE diagnosis was a reliable indicator that AC could be safely withdrawn in patients who were without hypercoagulability risk. *Nucl Med Commun* 36:162–167 © 2015 Wolters Kluwer Health | Lippincott Williams & Wilkins.

*Nuclear Medicine Communications* 2015, 36:162–167

**Keywords:** duration of anticoagulant therapy, follow-up, pulmonary embolism, ventilation/perfusion single-photon emission computed tomography

<sup>a</sup>Clinic for Nuclear Medicine, <sup>b</sup>Clinic for Pulmonology, Clinical Centre, University Hospital of Sarajevo, Sarajevo, Bosnia and Hercegovina, <sup>c</sup>Department of Medical Imaging and Physiology, Skane University Hospital and Lund University, Lund, Sweden and <sup>d</sup>Department of Experimental and Clinical Medicine, University of Florence, Florence, Italy

Correspondence to: Marika Bajc, MD, PhD, Skane university hospital and Lund University, Lund, Sweden  
e-mail: marika.bajc@med.lu.se

Received 11 June 2014 Revised 4 September 2014  
Accepted 5 September 2014

## Introduction

Pulmonary embolism (PE) affects one in 1000 individuals every year and is one of the most common preventable causes of death among hospital in-patients [1].

PE cannot be diagnosed solely on clinical grounds because symptoms and signs are often nonspecific. However, clinical evaluation is vital in selecting patients for further objective testing. Furthermore, laboratory tests, such as chest radiographs, ECGs or the measurement of D-dimer, may assist in stratification of clinical probability.

To diagnose PE, objective diagnostic imaging is necessary. This has traditionally been carried out with pulmonary angiography, which can visualize intravascular filling defects due to emboli, or with lung scintigraphy, which shows the perfusion defects that are caused by emboli. However, because of its invasiveness and the need for high-level expertise, conventional pulmonary angiography is no longer widely used. Multidetector computed tomographic angiography is a fast procedure used in most centres worldwide to establish a diagnosis of PE. Yet, it is contraindicated in a substantial number of patients as shown in the study by Stein *et al.* [2] and by Gutte *et al.* [3]. Multidetector computed tomographic angiography has a sensitivity to PE that, in some circumstances, is as low as 78%, which is too low to completely exclude the diagnosis [2]. The high radiation dose absorbed in the breast is another major disadvantage [4].

This is an open access article distributed under the terms of the Creative Commons Attribution-NonCommercial-NoDerivatives 3.0 License, where it is permissible to download and share the work provided it is properly cited. The work cannot be changed in any way or used commercially.

Ventilation/perfusion single-photon emission computed tomography (V/P SPECT) is a recommended technique that establishes the diagnosis in most patients suspected of having PE [3,5–7]. PE is excluded when perfusion is normal, whereas it is confirmed in the presence of segmental and/or subsegmental perfusion defects in areas with preserved ventilation (mismatch). Applying holistic interpretation criteria, V/P SPECT can be used to quantify the extent of PE as well as to establish alternative diagnoses [8–10].

The initial treatment of PE consists of unfractionated heparin or low-molecular-weight heparins (LMWH) for at least 5 days, in conjunction with oral anticoagulation (AC) during this period until the international normalized ratio attains the therapeutic range. The optimal duration of AC after PE is still a matter of debate. In general, the duration of treatment is determined by the balance between the subjective assessment of the risk of recurrent PE after discontinuing AC and the risk of AC-related bleeding while on vitamin K antagonists [11]. The risk of recurrent PE is deemed low when PE is provoked by a reversible risk factor such as surgery or trauma. Under these circumstances, 3-month AC is regarded as sufficient. Conversely, the risk of recurrence is deemed high when PE is unprovoked or associated with persistent risk factors (e.g. cancer). In this case, prolonged AC (6 months or more) is warranted [12].

The objective of this study was to establish whether the duration of AC therapy can be tailored, on an objective basis, by using V/P SPECT and to assess the extent of residual perfusion defects over time. In particular, we addressed the following questions:

Is the normalized perfusion at 3 months of initial PE diagnosis a satisfactory indicator for deciding the duration of AC therapy?

Is it safe to withdraw AC at 3 months if perfusion recovery is complete in patients without hypercoagulability risk?

## Patients and methods

### Study protocol

The study was approved by the ethical committee in Sarajevo (Klinički Centar Univerziteta u Sarajevu). All patients signed an informed consent form before being included in the study. A total of 269 consecutive patients with suspected PE were examined from September 2011 to September 2012 at the Department of Nuclear Medicine University Hospital in Sarajevo using V/P SPECT. The referring physicians suspected PE on the basis of relevant clinical symptoms and signs, predisposing risk factors and elevated D-dimer levels (cutoff 0.55 mg/l).

On the basis of the design of the study patients who experienced earlier PE and those who could not be followed up were excluded from the study.

Patients with first time PE and who accepted to participate in the study were included.

Patients with a confirmed diagnosis of PE received AC therapy and were re-evaluated by V/P SPECT 3 months after the initial diagnosis. If V/P SPECT was normalized, AC therapy was discontinued if there were no other medical reasons to continue treatment. In patients with persistent perfusion defects, AC therapy was maintained, and the patients were re-examined by V/P SPECT after a further 3 months of treatment.

All the patients with PE at inclusion were instructed to contact their physicians if they experienced new symptoms suggesting a recurrent episode of PE. Bleeding events while on AC therapy were also recorded.

### Quantitative V/P SPECT

V/P SPECT is performed as a 1-day protocol starting with inhalation of aerosolized  $^{99m}\text{Tc}$ -Technegas (Cyclomedica Ltd, Lucas Heights, New South Wales, Australia) while in a supine position, until about 30 MBq has reached the lung. Immediately thereafter, and without patient movement, 120 MBq  $^{99m}\text{Tc}$ -MAA (TechneScan LyoMAA; Mallinckrodt Medical BV, Petten, the Netherlands) is given intravenously for the perfusion study. Patients carefully maintain their supine position during V/P acquisition. Immobilization lasting 20 min is usually well tolerated even by critically ill patients. The methodology has been described in full elsewhere [8,13]. Quantification of PE was made by counting segments or subsegments showing a complete or relative mismatch, and expressing this figure as a percentage of total lung parenchyma [5,14–17]. A segmental reduction or a subsegmental total deficiency of function was attributed one point, and segmental total deficiency was attributed two points. Each lung comprises nine segments, representing 18 points. Mismatch defects were expressed as mismatch points, which after division by 36 give the percentage of the lung that is embolized. All regions with V/P defects were calculated to estimate the reduction in total lung function. Recurrent PE was defined if a new perfusion defect was objectively visualized by V/P SPECT in a patient at one of the control stages.

### Statistical analysis

Differences between groups were assessed by Fisher's exact test for categorical variables and by Mood's median test for continuous variables. The Wilcoxon matched pairs signed-rank test was used to compare PE extent between initial examination and 3 and 6 months' follow-up. Continuous variables in the text and in the tables are reported as median and interquartile range.

## Results

### Sample

PE was diagnosed by V/P SPECT in 37% (100/269) of the cases. Patients with PE did not differ significantly from those without PE as regards age, sex or prevalence

Fig. 1



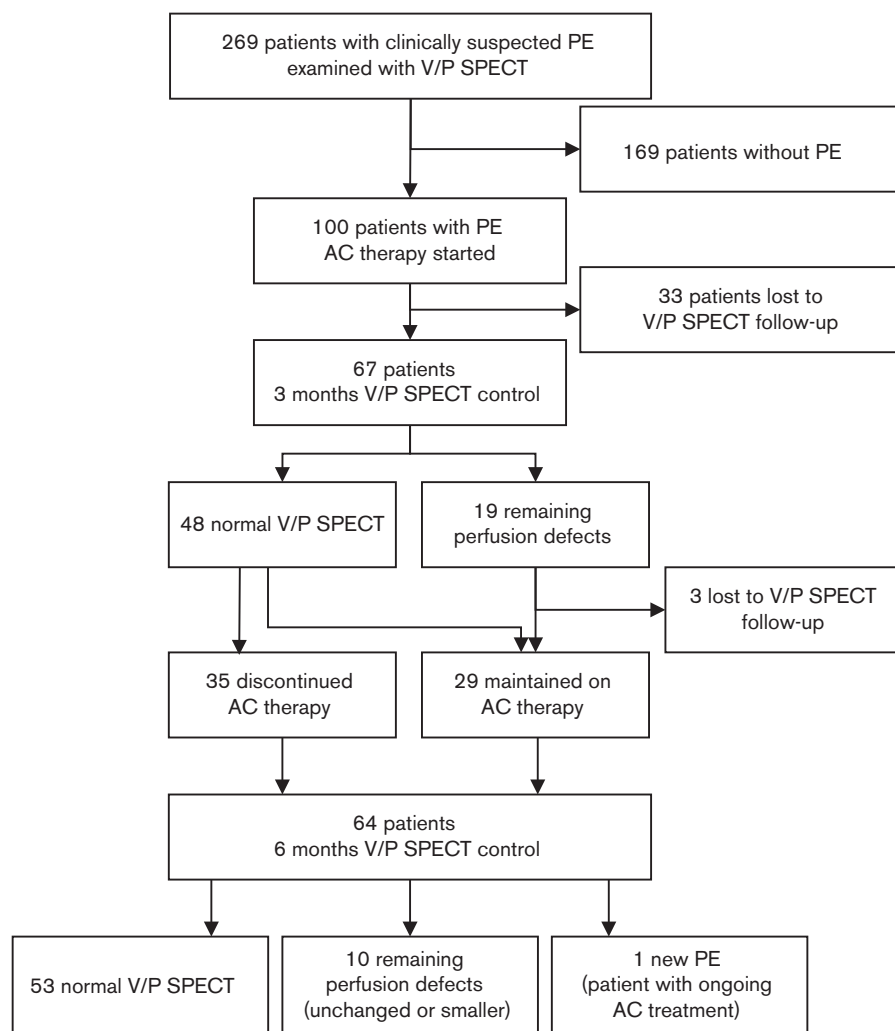

Flow chart illustrating the number of patients in the study, results from V/P SPECT follow-up examinations and AC therapy duration. AC, anticoagulant; PE, pulmonary embolism; V/P SPECT, ventilation/perfusion single-photon emission computed tomography.

of most comorbid conditions. However, patients with PE showed significantly higher incidence of symptoms such as acute dyspnoea, chest pain and syncope compared with those without. Of the 169 patients in whom PE was excluded by V/P SPECT, 95 had normal V/P SPECT and 74 had V/P abnormalities consistent with disorders other than PE, such as pneumonia, tumours, empyema, chronic obstructive pulmonary disease and left heart failure. The flow chart in Fig. 1 summarizes the number of patients included, treatment time, number of completed V/P SPECT examinations and results from V/P SPECT.

The median extent of the perfusion defects at the time of PE diagnosis was 20% (interquartile range, 15–35%) (Table 1). Of the 100 patients with PE, one of the patients received unfractionated heparin, and the remaining 99 patients received LMWH.

**Table 1 Extent of perfusion defects at diagnosis and after 3 and 6 months of AC therapy**

Patients with PE	Extent of perfusion defects (%)				
	Diagnosis	3 months		6 months	
All ( $n=64$ ) <sup>a</sup>	20 (15–35)	0* (0–10)	0 <sup>†</sup> (0–0)	0 (0–0)	0 (0–0)
3-month AC ( $n=35$ )	20 (20–30)	0* (0–0)	0 (0–0)	0 (0–0)	0 (0–0)
6-month AC ( $n=29$ )	27.5 (20–40)	10* (0–15)	0 (0–10)	0 (0–10)	0 (0–10)

Data are represented as median and interquartile range (in parentheses).

AC, anticoagulation; PE, pulmonary embolism.

<sup>a</sup>36 patients were lost to scintigraphic follow-up at 6 months.

\* $P < 0.001$  versus diagnosis.

<sup>†</sup> $P < 0.05$  versus 3 months.

### Follow-up

#### Patients lost to V/P SPECT follow-up

As shown in Fig. 1, 36 patients were lost to V/P SPECT follow-up, three of them not until the 6-month control.

The reason was that 20 patients moved away from Sarajevo, three were psychiatrically ill, three became pregnant, three died and seven decided not to participate in the study on grounds of inconvenience. The 20 patients who left Sarajevo were all followed up clinically and by telephone contact. All 20 patients were treated with AC therapy for at least 6 months. No adverse events were recorded among these 20 patients. The cause of death in the three patients who died was cardiac disease, unrelated to the PE event. The three pregnant women stayed on LMWH throughout their pregnancy.

#### Patients with completed V/P SPECT follow-up

Sixty-four of the patients with PE completed the 6-month period of scintigraphic follow-up. The timing of perfusion recovery for all patients is displayed in Fig. 2 and in Table 1.

AC treatment was discontinued after 3 months in 35 (73%) of the 48 patients with normal perfusion (Fig. 1). None of these 35 patients had recurrent episodes of PE following withdrawal of AC.

Thirteen patients with normal perfusion were kept on AC therapy. In three of them AC was maintained due to hereditary thrombophilia (mutations in factor V Leiden or prothrombin gene). In the 10 other patients, the reasons for prolonged AC were incomplete recanalization of lower limb deep vein thrombosis ( $n=5$ ) or immobilization due to severe trauma ( $n=5$ ).

Fig. 2



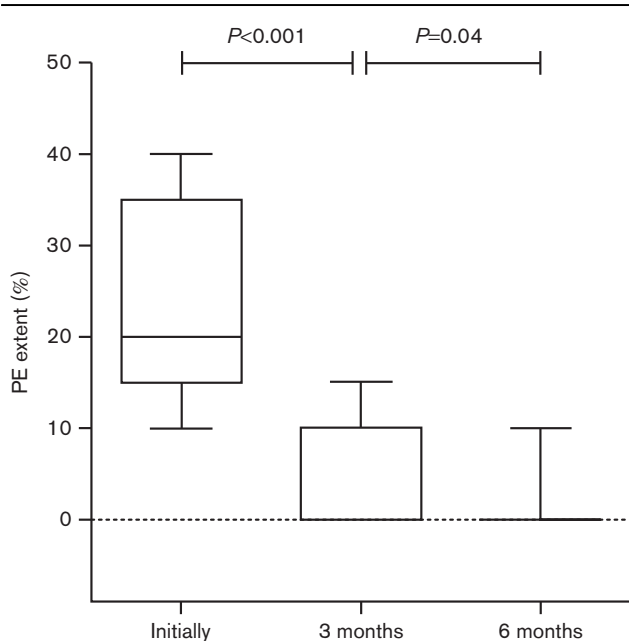

Box and whiskers plot of PE extent at the time of diagnosis and PE extent after 3 and 6 months for all patients. Whiskers represent the 10–90% percentile. PE, pulmonary embolism.

The 16 patients who had residual perfusion defects on V/P SPECT at 3 months after initial diagnosis were also kept on AC for at least 3 more months. However, one patient who received 6 months' treatment had an additional PE event observed at 6 months' follow-up.

Fifty-three patients showed complete recovery of pulmonary perfusion at 6 months. All patients with normal perfusion at this time and no persistent risk factors for recurrent PE stopped therapy. Eleven patients who had persistent perfusion defects at the end of the follow-up period were kept on indefinite AC therapy.

No bleeding events were observed in any of patients during the 6 months' follow-up.

The extent of perfusion defects over time in the patients who were treated for 3 and 6 months is shown in Table 1. No significant difference in initial PE extent was found in patients treated for 3 months compared with those treated for 6 months ( $P=0.08$ ).

Figure 3 shows V/P SPECT images of a patient with PE who had residual defects during the 6-month follow-up period. Figure 4 shows a patient in whom the perfusion returned to normal after an episode of acute PE.

Fig. 3



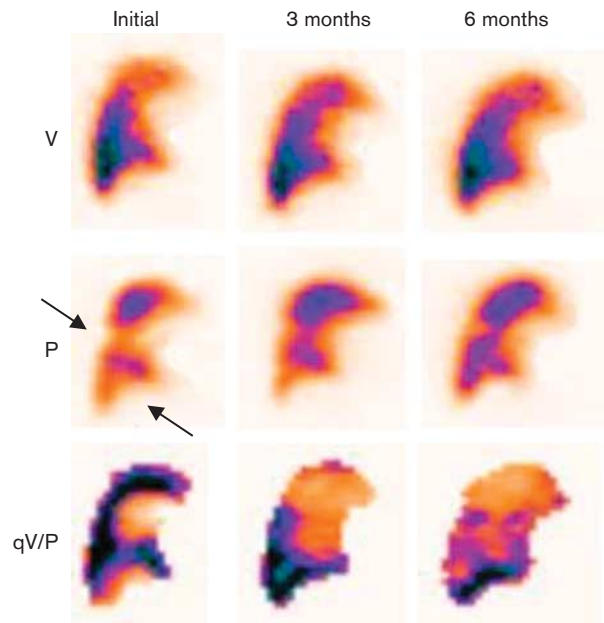

Sagittal V/P SPECT images of a patient with PE (arrow) at initial examination. Only partial regression of the perfusion defects is seen during the follow-up period and there remain perfusion defects at 6 months. P, perfusion; PE, pulmonary embolism; qV/P, V/P quotient; V, ventilation; V/P SPECT, ventilation/perfusion single-photon emission computed tomography.

Fig. 4



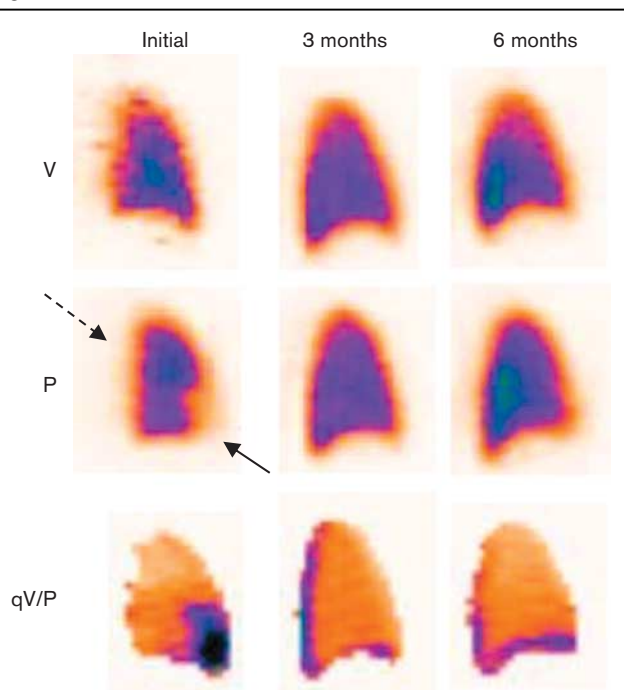

Sagittal V/P SPECT images of a patient with PE (arrow) and pleural fluid (intercepted arrow) at initial examination. Perfusion returns to normal at 3 months and remains normal at 6 months' control. P, perfusion; PE, pulmonary embolism; qV/P, V/P quotient; V, ventilation; V/P SPECT, ventilation/perfusion single-photon emission computed tomography.

## Discussion

This prospective study included patients with first episode of PE who underwent clinical and V/P SPECT follow-up. The objective was to establish whether the duration of AC therapy can be tailored, on an objective basis, by using V/P SPECT and to assess the extent of residual perfusion defects over time.

Complete resolution of PE occurred in 72% of the patients at the end of 3 months – that is, at the end of the first control stage. AC therapy was discontinued in these patients unless they had potential predisposing factors for PE recurrence, such as incomplete recanalization of deep vein thrombosis, prolonged immobilization or documented thrombophilia.

The proportion of patients observed in this study with normal perfusion after 3 months is in keeping with an earlier report in which as many as 70% of the sampled individuals had normal pulmonary perfusion at 3 months of PE diagnosis [15]. In that study patients with perfusion defects at 3 months still had persistent perfusion defects at 6 months [15]. In the present report five (35%) of 14 patients improved further at 6 months but none of them had perfusion defects larger than 15% at 3 months' V/P SPECT control. One patient with residual perfusion defects had recurrent PE during follow-up.

By using lung scintigraphy, it was shown that perfusion improved in 78% of patients treated with LMWH after only 5 days regardless of initial PE extent [18]. The average reduction of PE extent was 44%. Similar results were observed after treatment of acute PE with intravenous heparin for 7 days [18]. A fast resolution of the embolic burden reflects an efficient thrombolytic capacity in most patients. However, the individual ability to lyse clots may differ markedly between patients. Anticoagulant therapy brings about bleeding complications in up to 5% of patients yearly [18]. Thus, there is a need to achieve a better balance between therapeutic benefits and risk based on the time-course of PE resolution.

In the retrospective study by Alhadad *et al.* [14], PE recurrence was frequent in patients with residual perfusion defects. These findings underscore the importance of scintigraphic follow-up in patients with an established diagnosis of PE. In a study by Wartski *et al.* [18], the proportion of patients with residual perfusion defects at 3 months of PE diagnosis was higher than that in our study. Similarly, Miniati *et al.* [19] reported that pulmonary perfusion is completely restored in 65% of the patients who survived 1 year after acute, massive PE. These differences may reflect the baseline characteristics of the patients included in the studies.

Our study addresses the issue of what is the optimal duration of AC by incorporating V/P SPECT in follow-up. In our opinion, V/P SPECT is the imaging modality of choice as it carries a substantially lower radiation burden as compared with MD-CT. In addition, V/P SPECT is sensitive enough to detect small residual perfusion defects that are often missed on MD-CT.

Moreover, the study confirmed our earlier results of the importance of scintigraphically following up PE patients, not only to adjust the duration of AC but also to identify those patients who feature persistent, large perfusion defects and might be at risk of developing chronic thromboembolic pulmonary hypertension [18]. In other words, the method had multiple benefits that other existing procedures do not, with potentially fatal consequences [18].

## Study limitations

We acknowledge that our study has limitations. First, the sample is relatively small and originates from a single referral centre. Second, the follow-up period was limited to the 6 months following the initial diagnosis. Third, sequential V/P SPECT studies could not be obtained in all the patients with established PE. Therefore, our findings should be confirmed on a bigger cohort and preferably in broader multicentre studies.

## Conclusion

Normalization of perfusion at 3 months of PE diagnosis was a reliable indicator that AC could be safely withdrawn

in the case of patients who were without hypercoagulability risk. Tailoring AC treatment is feasible by incorporating V/P SPECT in the clinical decision tree. The short-term regimen appears safe whenever pulmonary perfusion is normal after 3 months of the embolic event in the absence of persistent risk factors for PE recurrence. The first results indicate that V/P SPECT can be successfully used for follow-up and for tailoring AC therapy after acute PE. The results merit further study.

### Acknowledgements

The authors acknowledge the support from the Cantonal Ministry of health, Sarajevo. This study was partly financed by the Region of Scania (ALF and SUS funds), Sweden.

Authors' contributions: A.B. carried out the study and interpreted the results. E.O. contributed to data acquisition and analysis and provided administrative support. V.C. and M.R. were the clinicians responsible for patient care. A.B. interpreted the results. M.M. was involved in study design and in critical revision of the manuscript. J.J. contributed to the study design, statistical analysis and manuscript drafting. M.B. designed the study and drafted the manuscript. All authors read and approved the final version of the manuscript.

### Conflicts of interest

There are no conflicts of interest.

### References

- Silverstein MD, Heit JA, Mohr DN, Petterson TM, O'Fallon WM, Melton LJ 3rd. Trends in the incidence of deep vein thrombosis and pulmonary embolism: a 25-year population-based study. *Arch Intern Med* 1998; **158**:585–593.
- Stein PD, Fowler SE, Goodman LR, Gottschalk A, Hales CA, Hull RD, *et al.* PIOPED II Investigators. Multidetector computed tomography for acute pulmonary embolism. *N Engl J Med* 2006; **354**:2317–2327.
- Gutte H, Mortensen J, Jensen CV, Johnbeck CB, von der Recke P, Petersen CL, *et al.* Detection of pulmonary embolism with combined ventilation-perfusion SPECT and low-dose CT: head-to-head comparison with multidetector CT angiography. *J Nucl Med* 2009; **50**:1987–1992.
- Hurwitz LM, Yoshizumi TT, Reiman RE, Paulson EK, Frush DP, Nguyen GT, *et al.* Radiation dose to the female breast from 16-MDCT body protocols. *Am J Roentgenol* 2006; **186**:1718–1722.
- Bajc M, Olsson B, Palmer J, Jonson B. Ventilation/perfusion SPECT for diagnostics of pulmonary embolism in clinical practice. *J Intern Med* 2008; **264**:379–387.
- Leblanc M, Leveillé F, Turcotte E. Prospective evaluation of the negative predictive value of V/Q SPECT using <sup>99m</sup>Tc-Technegas. *Nucl Med Commun* 2007; **28**:667–672.
- Lemb M, Pohlhelm H. Pulmonary thromboembolism: a retrospective study on the examination of 991 patients by ventilation/perfusion SPECT using Technegas. *Nuklearmedizin* 2001; **40**:179–186.
- Bajc M, Olsson C-G, Palmer J, Jonson B. Quantitative ventilation/perfusion SPECT (QV/P SPECT): a primary method for diagnosis of pulmonary embolism. In: Freeman LM, editor. *Nuclear medicine annual*. Philadelphia: Lippincott Williams & Wilkins; 2004. pp. 173–186.
- Jögi J, Ekberg M, Jonson B, Bozovic G, Bajc M. Ventilation/perfusion SPECT in chronic obstructive pulmonary disease: an evaluation by reference to symptoms, spirometric lung function and emphysema, as assessed with HRCT. *Eur J Nucl Med Mol Imaging* 2011; **38**:1344–1352.
- Jögi J, Palmer J, Jonson B, Bajc M. Heart failure diagnostics based on ventilation/perfusion single photon emission computed tomography pattern and quantitative perfusion gradients. *Nucl Med Commun* 2008; **29**:666–673.
- Savina EN, Couturaud F. Optimal duration of anticoagulation of venous thromboembolism. *J Mal Vasc* 2011; **36** (Suppl 1):S28–S32.
- Boutitie F, Pinede L, Schulman S, Agnelli G, Raskob G, Julian J, *et al.* Influence of preceding length of anticoagulant treatment and initial presentation of venous thromboembolism on risk of recurrence after stopping treatment: analysis of individual participants' data from seven trials. *BMJ* 2011; **342**:d3036.
- Palmer J, Bitzén U, Jonson B, Bajc M. Comprehensive ventilation/perfusion SPECT. *J Nucl Med* 2001; **42**:1288–1294.
- Alhadad A, Miniati M, Alhadad H, Gottsäter A, Bajc M. The value of tomographic ventilation/perfusion scintigraphy (V/P SPECT) for follow-up and prediction of recurrence in pulmonary embolism. *Thromb Res* 2012; **130**:877–881.
- Begic A, Jögi J, Hadziredzovic A, Kucukalic-Selimović E, Begovic-Hadzimiratovic S, Bajc M. Tomographic ventilation/perfusion lung scintigraphy in the monitoring of the effect of treatment in pulmonary embolism: serial follow-up over a 6-month period. *Nucl Med Commun* 2011; **32**:508–514.
- Olsson CG, Bitzén U, Olsson B, Magnusson P, Carlsson MS, Jonson B, Bajc M. Outpatient tinzaparin therapy in pulmonary embolism quantified with ventilation/perfusion scintigraphy. *Med Sci Monit* 2006; **12**:P19–P13.
- Baile EM, King GG, Müller NL, D'Yachkova Y, Coche EE, Paré PD, Mayo JR. Spiral computed tomography is comparable to angiography for the diagnosis of pulmonary embolism. *Am J Respir Crit Care Med* 2000; **161** (Pt 1):1010–1015.
- Wartski M, Collignon MA. Incomplete recovery of lung perfusion after 3 months in patients with acute pulmonary embolism treated with antithrombotic agents. THESEE Study Group. Tinzaparin ou Heparin Standard: Evaluation dans l'Embolie Pulmonaire Study. *J Nucl Med* 2000; **41**:1043–1048.
- Miniati M, Monti S, Bottai M, Scoscia E, Bauleo C, Tonelli L, *et al.* Survival and restoration of pulmonary perfusion in a long-term follow-up of patients after acute pulmonary embolism. *Medicine (Baltimore)* 2006; **85**:253–262.