

# Idiopathic Angioedema and Urticarial Vasculitis in a Patient with a History of Acquired Haemophilia.

Christiansen, Julie; Kahn, Robin; Schmidtchen, Artur; Berggård, Karin

Published in: Acta Dermato-Venereologica

10.2340/00015555-1909

2015

### Link to publication

Citation for published version (APA):

Christiansen, J., Kahn, R., Schmidtchen, A., & Berggård, K. (2015). Idiopathic Angioedema and Urticarial Vasculitis in a Patient with a History of Acquired Haemophilia. Acta Dermato-Venereologica, 95(2), 227-228. https://doi.org/10.2340/00015555-1909

Total number of authors:

## General rights

Unless other specific re-use rights are stated the following general rights apply: Copyright and moral rights for the publications made accessible in the public portal are retained by the authors and/or other copyright owners and it is a condition of accessing publications that users recognise and abide by the legal requirements associated with these rights

- Users may download and print one copy of any publication from the public portal for the purpose of private study or research.

  • You may not further distribute the material or use it for any profit-making activity or commercial gain

  • You may freely distribute the URL identifying the publication in the public portal

Read more about Creative commons licenses: https://creativecommons.org/licenses/

If you believe that this document breaches copyright please contact us providing details, and we will remove access to the work immediately and investigate your claim.

**LUND UNIVERSITY** 

#### SHORT COMMUNICATION

## Idiopathic Angioedema and Urticarial Vasculitis in a Patient with a History of Acquired Haemophilia

### Julie Christiansen<sup>1</sup>, Robin Kahn<sup>2</sup>, Artur Schmidtchen<sup>1</sup> and Karin Berggård<sup>1\*</sup>

<sup>1</sup>Division of Dermatology and Venereology, and <sup>2</sup>Department of Pediatrics, Department of Clinical Sciences Lund, Lund University, SE-221 85 Lund, Sweden. \*E-mail: Karin.Berggard@skane.se

Accepted Jun 5, 2014; Epub ahead of print Jun 10, 2014

Angioedema is a potentially life-threatening disease categorised into several forms such as allergic, hereditary, acquired autoimmune and idiopathic. Allergic angioedema is dependent on histamine release, whereas mutations in the C1-inhibitor and factor XII genes have been described in hereditary angioedema (1, 2). Bradykinin-induced acquired angioedema is often caused by antibodies to C1-inhibitor, increased consumption of C1-inhibitor in cases of malignancies or autoimmune diseases (2, 3). Angioedema may also be idiopathic (4). Bradykinin, released during activation of the kallikrein-kinin system, is the main mediator of oedema in hereditary angioedema. It is assumed that the kallikrein-kinin system, linked to the coagulation system via factor XI and factor XII, is also activated in cases of idiopathic angioedema (5, 6). Here, we report an unusual case of therapy resistant idiopathic angioedema, normocomplementaemic urticarial vasculitis and a history of autoimmune acquired haemophilia. Emerging evidence suggests that coagulation and inflammatory responses are interlinked (7–9), as illustrated by this case.

## CASE REPORT

A 71-year-old man was, apart from a history of hypertension and a minor stroke without sequelae, healthy until he developed a peri-/myocarditis of unknown cause. One year later he developed autoimmune haemophilia with antibodies to factor VIII (10). The patient had no other autoimmune disease at the time of diagnosis, but had a high titre of anti-nuclear antibodies (ANA; ≥54 IU/ml), speckled pattern. Following treatment with high-dose glu-cocorticoids, anti-factor VIII autoantibodies could no longer be detected. However, while the patient was still on prednisolone 10 mg/day (less than 5 months after the diagnosis of autoimmune haemophilia), bruises were gradually replaced by non-pruritic

erythematous urticarial lesions that remained for more than 24 h and healed with hyperpigmentation (Fig. 1a and b). Skin biopsies showed leucocytoclastic vasculitis and the patient was diagnosed with urticarial vasculitis. Immunofluorescence analysis showed fibrinogen deposits around blood vessels. Subsequently, severe episodes of angioedema (Fig. 1c), including the face, extremities and upper airways, occurred on multiple occasions and the patient underwent emergency coniotomy on one occasion. Angioedema and urticarial vasculitis always occurred concurrently. Treatment with antihistamines, hydroxychloroquine, tranexamic acid or prednisolone (≤80 mg/day) had no effect.

A combination of azathioprine 100 mg and dapsone 150 mg daily finally rendered complete recovery from skin lesions and angioedema, but due to side effects, dapsone was discontinued after a few weeks. For almost 3 years the patient was successfully treated with azathioprine. About a month after azathioprine was tapered down, urticarial vasculitis and angioedema reappeared and treatment with azathioprine in high dose was insufficient, even in combination with high dose prednisolone. After 4 months the patient was given colchicine in combination with azathioprine, which finally relieved symptoms. The patient is now since almost 4 years on a maintenance treatment of azathioprine and colchicine.

Apart from medications given to treat vasculitis and angioedema, the patient was taking esomeprazole, but no other drugs. He had never been given ACE-inhibitors. There was no family history of angioedema or connective tissue disease and no underlying disease could be found. Levels of C3 and C4 were normal, whereas levels of C1q and C1-inhibitor were elevated (Table S1¹). C1-inhibitor function, complement activation, level of ACE, IgE-levels, histamine-release test for chronic urticaria, ENA, ANCA, anti-ds-DNA, anti-C1q and anti-cardiolipin antibodies were all normal. Apart from a high titre of speckled pattern ANA, an APTT in the upper normal range, decreased levels of factor XII and highly elevated levels of bradykinin (960–1,680 pg/ml, measured according to (11, 12), with plasma from remission phase (279 pg/ml) tested in the same assay), all laboratory data including other coagulation

1http://www.medicaljournals.se/acta/content/?doi=10.2340/00015555-1909

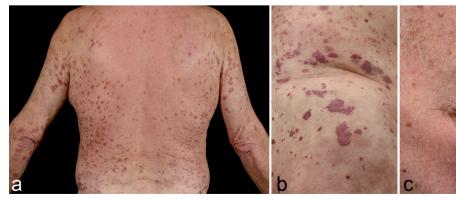

Fig. 1. (a) Back with erythematous urticarial lesions of various age. (b) Closer view of urticarial vasculitis of the right hip and waist. (c) Haemorrhagic angioedema of the eyelids.

factors were normal. During remission, levels of bradykinin, factor XII, C1inh and C1q were normalised (Table S11).

#### DISCUSSION

To our knowledge, this is the first reported case of angioedema and urticarial vasculitis associated with autoimmune haemophilia. Months before the development of urticarial vasculitis and angioedema, the patient suffered from acquired haemophilia, which is an auto-immune disease caused by an inhibitory antibody to factor VIII. The disease occurs in about 1/1,000,000 individuals each year and ~20% of the cases are associated with other autoimmune diseases (10).

The case has many clinical similarities to hypocomplementaemic urticarial vasculitis with angioedema. but in contrast to this condition complement levels (C1-inhibitor and C1g) were increased during disease periods and no antibodies to C1q or C1-inhibitor were detected. Urticarial vasculitis is considered a type III hypersensitivity reaction in which immune complexes are deposited in the vessel walls leading to tissue damage. Angioedema is present in ~40% of patients with urticarial vasculitis (13, 14) of whom most have autoantibodies to C1q. Although our patient has some systemic lupus erythematosus (SLE) -like or SLE-associated features, such as a positive ANA and history of pericarditis and urticarial vasculitis, he did not fulfil the ACR criteria for SLE or any other autoimmune rheumatologic disease. Drug-induced disease could be ruled out since esomeprazole, the only drug apart from glucocorticoids the patient was taking when the symptoms started, had been discontinued several years before the patient had his relapse. Although measuring levels of bradykinin is known to be difficult due to the short half-live of the peptide, we believe that with optimal sampling and handling of the plasma we measured correct levels of bradykinin. Indeed high levels of bradykinin have previously been demonstrated in autoimmune diseases (11).

We hypothesise that the patient's symptoms are related to an antibody-mediated malfunction of the kallikrein-kinin system, explaining the angioedema and elevated levels of bradykinin. Notably, autoantibodies that functionally interfere with enzymatic cascades have been described for thrombosis (15), glomerulonephritis (C3 nephritic factor), autoimmune haemophilia (for which the patient was treated) and acquired C1-inhibitor deficiency. It is noteworthy that the treatment of urticarial vasculitis with immunosuppressants dapsone, azathioprine and colchicine yielded complete recovery of the resistant angioedema, supporting the hypothesis that urticarial vasculitis and angioedema were signs of the same autoimmune disease. Off-label use of icatibant, a bradykinin B2 receptor antagonist, for the patient's idiopathic angioedema (5) was considered, but was not available for treatment. This unusual case illustrates that malfunctions of the complement system is indeed not the only mechanism behind bradykinin-induced angioedema and urticarial vasculitis. The case highlights the need for more studies of the role of the contact/coagulation system in these diseases. Indeed, increasing evidence points at strong links between coagulation and inflammation (7–9), and current research is focused on elucidating the molecular mechanisms involved.

#### **ACKNOWLEDGEMENTS**

This study was supported by Queen Silvia's Jubilee fond, the Royal Physiographic Society in Lund, Fanny Ekdahl's Foundation and the Hedberg Foundation (to RK). We thank Prof. Diana Karpman (Department of Pediatrics, Lund University), for valuable discussions.

#### REFERENCES

- 1. Bork K, Wulff K, Hardt J, Witzke G, Staubach P. Hereditary angioedema caused by missense mutations in the factor XII gene: clinical features, trigger factors, and therapy. J Allergy Clin Immunol 2009; 124: 129–134.
- Cugno M, Zanichelli A, Foieni F, Caccia S, Cicardi M. C1inhibitor deficiency and angioedema: molecular mechanisms and clinical progress. Trends Mol Med 2009; 15: 69–78.
- 3. Jackson J, Sim RB, Whelan A, Feighery C. An IgG autoantibody which inactivates C1-inhibitor. Nature 1986; 323: 722–724.
- Zingale LC, Beltrami L, Zanichelli A, Maggioni L, Pappalardo E, Cicardi B, et al. Angioedema without urticaria: a large clinical survey. CMAJ 2006; 175: 1065–1070.
- Colás C, Montoiro R, Fraj J, Garcés M, Cubero JL, Caballero T. Nonhistaminergic idiopathic angioedema: clinical response to icatibant. J Investig Allergol Clin Immunol 2012; 22: 520–521.
- Cugno M, Nussberger J, Cicardi M, Agostoni A. Bradykinin and the pathophysiology of angioedema. Int Immunopharmacol 2003; 3: 311–317.
- Amara U, Flierl MA, Rittirsch D, Klos A, Chen H, Acker B, et al. Molecular intercommunication between the complement and coagulation systems. J Immunol 2010; 185: 5628–5636.
- Esmon CT. The interactions between inflammation and coagulation. Br J Haematol 2005; 131: 417–430.
- Delvaeye M, Conway EM. Coagulation and innate immune responses: can we view them separately? Blood 2009; 114: 2367–2374.
- Collins PW, Percy CL. Advances in the understanding of acquired haemophilia A: implications for clinical practice. Br J Haematol 2010; 148: 183–194.
- 11. Kahn R, Herwald H, Muller-Esterl W, Schmitt R, Sjogren AC, Truedsson L, et al. Contact-system activation in children with vasculitis. Lancet 2002; 360: 535–541.
- Kahn R, Hellmark T, Leeb-Lundberg LM, Akbari N, Todiras M, Olofsson T, et al. Neutrophil-derived proteinase 3 induces kallikrein-independent release of a novel vasoactive kinin. J Immunol 2009; 182: 7906–7915.
- Mehregan DR, Hall MJ, Gibson LE. Urticarial vasculitis: a histopathologic and clinical review of 72 cases. J Am Acad Dermatol 1992; 26: 441–448.
- 14. Tosoni C, Lodi-Rizzini F, Cinquini M, Pasolini G, Venturini M, Sinico RA, et al. A reassessment of diagnostic criteria and treatment of idiopathic urticarial vasculitis: a retrospective study of 47 patients. Clin Exp Dermatol 2009; 34: 166–170.
- Lopez LR, Dier KJ, Lopez D, Merrill JT, Fink CA. Anti-beta 2-glycoprotein I and antiphosphatidylserine antibodies are predictors of arterial thrombosis in patients with antiphospholipid syndrome. Am J Clin Pathol 2004; 121: 142–149.